

Case Report

It's not a Lung Abscess but it's a Tumor! A Case of Coexistent Pulmonary Fibrosis and Adenocarcinoma

Rebeca E Vazquez Nieves*, Monica Egozcue Dionisi and
Danessa Vazquez Ramos

Department of Pulmonary Medicine, Mayaguez Medical Center, Puerto Rico,
USA

Abstract

Pulmonary fibrosis is a form of interstitial lung disease that can be secondary to a known source but also of unknown cause. In the case of unknown source, it is called Idiopathic Pulmonary Fibrosis (IPF). Some risks factors for pulmonary fibrosis of known etiology are work related, like Hypersensitivity Pneumonitis, Collagen Vascular Diseases and smoking. It is very common in older adults and has been associated with increased risk for Non-Small Cell Lung Cancer (NSCLC). We present a case of occupational related pulmonary fibrosis and concomitant adenocarcinoma whose initial presentation was necrotizing pneumonia requiring hospitalization.

Introduction

Pulmonary Fibrosis is characterized by chronic, progressive fibrosing interstitial pneumonia and occurs primarily in older adults with and without smoking history. The patients may present with progressive dyspnea, clubbing, and lung "Velcro-like" sounds upon auscultation. It is characterized by a persistent severe hypoxia and hypoxemia more prominent on exertion. A significant number of patients with pulmonary fibrosis have risk factors, such as history of smoking, emphysema and environmental or occupational exposures. In the case of disease associated to exposures, the antigen is inhaled resulting in accelerated inflammatory response [1,2]. All these risks can predispose the patient to lung cancer [1]. This condition is

*Corresponding author: Rebeca E Vazquez Nieves, Department of Pulmonary Medicine, Mayaguez Medical Center, Puerto Rico, USA, Tel: +1 7876529200; +1 7879410125; E-mail: rebecavaz@gmail.com

Citation: Nieves REV, Dionisi ME, Ramos DV (2020) It's not a Lung Abscess but it's a Tumor! A Case of Coexistent Pulmonary Fibrosis and Adenocarcinoma. J Angiol Vasc Surg 5: 042.

Received: June 01, 2020; Accepted: June 12, 2020; Published: June 19, 2020

Copyright: © 2020 Nieves REV, et al. This is an open-access article distributed under the terms of the Creative Commons Attribution License, which permits unrestricted use, distribution, and reproduction in any medium, provided the original author and source are credited.

characterized by a persistent inflammatory state. The patients have an increased incidence of Non-Small Cell Lung Cancer (NSCLC) due to chronic inflammation causing DNA damage [1]. The findings of High Resolution chest CT scan (HRCT) may show area of acute inflammation, fibrosis, honeycombing and/or overlapping features. Biopsy should be considered if the findings are not typical of pulmonary fibrosis or are suggestive of coexisting pathologies in order to direct therapy accordingly.

Case Report

A 62-years-old smoker man was brought to the Emergency Room (ER) complaining of hemoptysis, weight loss, progressive cough, and dyspnea of four months of evolution associated to unquantified weight loss. Three days prior to his admission he started with worsening productive cough of green sputum, general malaise, fatigue and fever. The patient was the owner of a pizza truck and he used to cook burgers in the grill. He was exposed to the steam and flour without wearing any protective gear. One month before admission to our hospital he decided to visit a community pulmonologist because of progressive dyspnea and shortness of breath. A HRCT was recommended that showed findings characteristics of pulmonary fibrosis. A bronchoscopy was performed, but he did not return to the office for discussion of the results.

On evaluation at the emergency room the lung examination was significant for left inspiratory basilar dry crackles and absent right basilar breath sounds. There was no cyanosis or clubbing. He had an adequate oxygenation by pulse oximeter. The laboratories were remarkable for anemia, and increased erythrocyte cell rate 77 mm/hr and C-reactive protein 21.8 mg/dL. No leukocytosis neither bandemia were reported. The Chest x-ray showed increased bilateral interstitial markings and right lower lobe fluid filled cavitation (Figure 1). The Chest CT scan without contrast showed a right lower lobe thick cavity with associated parapneumonic effusion, bilateral interstitial markings, small blebs and paratracheal-hilar lymphadenopathy. In view of his clinical presentation the findings were suspicious for a lung abscess.

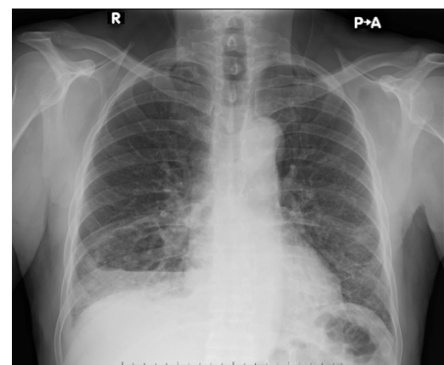

Figure 1: Right lower lobe cavitation and interstitial changes.

The patient was admitted to the Medicine Intensive Care Unit (MICU) due to severe cavitary pneumonia with high risk of complications and the possible need of a chest tube or surgery. During his stay at MICU he received empiric antibiotics. After 3 days of admission a Chest CT scan with IV contrast (Figure 2) reported similar findings suggestive of cavitary pneumonia and/or empyema, but now honeycombing changes were observed in the left lower lung. The IgE levels were normal; the titers for *Mycoplasma pneumoniae* and *Aspergillus* were negative as well as the influenza and galactomannan test. The case was consulted to the cardiothoracic surgeon. After the evaluation, the patient underwent right sided thoracotomy with lower lobectomy with mediastinal lymph node dissection and decortication. Intraoperatively a bronchoscopy with Bronchoalveolar Lavage (BAL) was performed. The BAL culture did not show growth of bacteria or fungi. He tolerated the procedure well without complications. The chest tube placed during the surgery was removed during the third post-operative day. The biopsy report (Figure 3) was consistent with invasive adenocarcinoma with acinar predominance with a size of 5.5 cm, no surgical margins involvement and was classified as T3N0M0. The tumor markers were negative for ALK and positive for PDL-1.

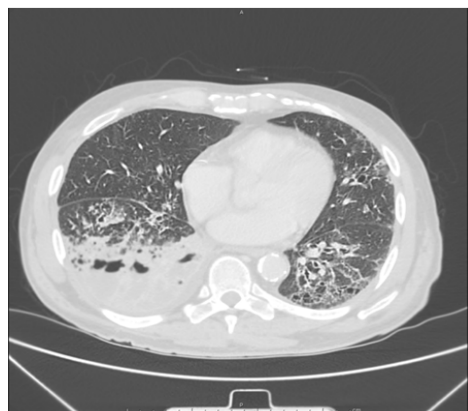

Figure 2: Right lower lobe cavitation and left honeycombing.

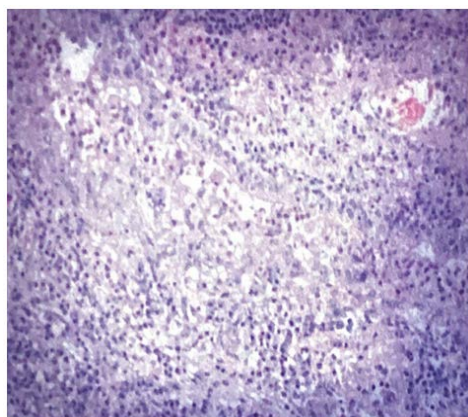

Figure 3: Right lower lung biopsy- Adenocarcinoma.

On six-minute walk test he was able to walk 300 m with evidence of oxygen desaturation less than 88% for 72% of the duration of the test for which he was started on therapy with oxygen at 3L/minute

on exertion and while sleeping. The postoperative spirometry showed moderately severe restrictive ventilator impairment. Upon discharge, he was evaluated by the Oncologist, who recommends starting chemotherapy with Carboplatin and Pemetrexed every 21 days for 4 cycles. He achieved remission after completion of four cycles of chemotherapy. His overall functional capacity has improved, now he is able to do his activities of daily living without assistance, including home chores. The oxygen therapy was discontinued. He continues with active surveillance for lung cancer and is pending to do a PET CT scan.

Discussion

The patients with pulmonary fibrosis are at high risk to develop lung cancer. Since 1965 there has been a debate about whether lung cancer may precede pulmonary fibrosis and influence the development of fibrosis, but recent evidence supports the view that lung cancer may also occurs as a late complication of it [3-6]. Some studies have associated the involvement of epigenetics. The most common type of lung cancers is squamous cell carcinomas followed by adenocarcinomas [3].

This case illustrates that pulmonary fibrosis may coexist with NSCLC. Malignancy maybe associated to underlying occupational exposures, smoking or the fibrosis itself. Also, it could be secondary to genetic, molecular and cellular processes. It reminds us of the importance to take into consideration that both conditions may coexist. The Chest CT scan may reveal lobulated-nodular lesions with soft tissue attenuation or ground glass opacities in the absence of a mass or characteristics findings of neoplasm. Also, it is important to take into consideration the use of HRCT in cases of cavitary pneumonia and in the case of a suspicious of an interstitial lung disease. HRCT is able to demonstrate specific features of ILD. Some of these features include ground glass opacities; reticular infiltrates and honeycombing that enable the differential diagnosis to be narrowed [7]. It provides information that cannot be determined from clinical history and spirometry [8]. Therefore, HRCT has an impact in decreasing for surgical lung biopsy and improve management in clinical practice. Sometimes if HRCT is not available or diagnosis is uncertain the tissue biopsy should be considered to institute the adequate treatment. To diagnose lung cancer in the basis of cavitary pneumonia is very challenging. It is a baffling diagnosis and a coin flip to think in cancer when pneumonia is your first diagnosis.

This case shows us that not always what looks like a pneumonia is pneumonia but patient with a diagnosis of pulmonary fibrosis associated to smoking and occupational exposure can present with other pathology like lung cancer. Primary lung cancer cavitation is not uncommon but malignant diagnosis is very challenging because the nonmalignant lesions sometimes mimic malignant ones. The most common histological types are Squamous cell carcinoma and Adenocarcinoma, Lung cavitation related to cancer is secondary to rapid tumor growth that exceeds the blood supply causing necrosis [9]. Cavitation related to cancer is associated with poor prognosis. The relationship between pulmonary fibrosis and cancer was established since 1965 and there are involved multiple common genetic, molecular, and cellular processes [1,3,10-12]. Some of these are myofibroblast activation and uncontrolled proliferation, alterations of growth factors expression, and large genetic and epigenetic variations [1]. Thus, the diagnosis of lung cancer with atypical presentation in a patient with pulmonary fibrosis requires a high index of suspicion and

should be considered in any patient presenting with this lung disease. The definitive diagnosis requires tissue biopsy to establish the correct diagnosis and to determine the early treatment to prevent cancer extension and improve survival.

There are some specific antifibrotic agents that are used for Idiopathic Pulmonary Fibrosis (IPF), but recently have been used for cancer related to IPF in combination with chemotherapy. Two of these therapies are Nintedanib and Pirfenidone [1]. Nintedanib is approved as a second line treatment in NSCLC, and Pirfenidone has shown anti-neoplastic effects in preclinical studies. The studies have observed a partial remission of the primary tumor and disseminations [13]. The Nintedanib as a monotherapy have showed to be very effective in patients with NSCLC who are unable to tolerate the cytotoxic effects of chemotherapy [13]. Regarding Pirfenidone, it has showed a diminished tumor growth and tumor size in vivo, and to reactivate the local immune in conjunction with current immunotherapies [14]. IPF increases the risk for lung cancer but there are others factors involved to be considered like cellular process dysregulation, epigenetics and genetics. In conclusion, NSCLC should be considered in patients with pulmonary fibrosis. Its diagnosis is very challenging and tissue biopsy may be needed when HRCT is not available or the diagnosis is uncertain. Current approved IPF therapy may be very effective in treating the cancer and the IPF but still uncertain and is under research [1,2,14]. It is important to think in malignancy as a differential diagnosis when cavitation is present in a patient with pulmonary fibrosis. At the moment chemotherapy and immunotherapy are the only therapies that have been described for lung cancer related to non-IPF. The early diagnosis and treatment may prevent cancer extension.

References

1. Ballester B, Milara J, Cortijo J (2019) Idiopathic Pulmonary Fibrosis and Lung Cancer: Mechanisms and Molecular Targets. *Int J Mol Sci* 20: 593.
2. Bargagli E, Bonti V, Ferrari K, Rosi E, Bindi A, et al. (2017) Lung Cancer in Patients with Severe Idiopathic Pulmonary Fibrosis: Critical Aspects. *In Vivo* 31: 773-777.
3. Yoo H, Jeong BH, Chung MJ, Lee KS, Kwon OG, et al. (2019) Risk factors and clinical characteristics of lung cancer in idiopathic pulmonary fibrosis: a retrospective cohort study. *BMC Pulmonary Medicine*. *BMC Pulm Med* 19:149.
4. Park J, Kim DS, Shim TS, Lim CM, Koh Y, et al. (2001) Lung cancer in patients with idiopathic pulmonary fibrosis. *Eur Respir J* 17: 1216-1219.
5. Le Jeune I, Gribbin J, West J, Smith C, Cullinan P, et al. (2007) The incidence of cancer in patients with idiopathic pulmonary fibrosis and sarcoidosis in the UK. *Respir Med* 101: 2534-2540.
6. Matsushita H, Tanaka S, Saiki Y, Hara M, Nakata K, et al. (1995) Lung cancer associated with usual interstitial pneumonia. *Pathol Int* 45: 925-932.
7. Turner-Warwick M, Lebowitz M, Burrows B, Johnson A (1980) Cryptogenic fibrosing alveolitis and lung cancer. *Thorax* 35: 496-499.
8. Daniels CE, Jett JR (2005) Does interstitial lung disease predispose to lung cancer? *Curr Opin Pulm Med* 11: 431-437.
9. Mueller-Mang C, Grosse C, Schmid K, Stiebellehner L, Bankier AA (2007) What every radiologist should know about idiopathic interstitial pneumonias. *Radiographics* 27: 595-615.
10. Elicker BM, Kallianos KG, Henry TS (2017) The Role of High-Resolution Computed Tomography in the Follow-Up of Diffuse Lung Disease: Number 2 in the Series "Radiology" Edited by Nicola Sverzellati and Sujal Desai. *Eur Respir Rev* 26: 170008.
11. Shiratori T, Tanaka H, Tabe C, Tsuchiya J, Ishioka Y, et al. (2020) Effect of Nintedanib on Non-Small Cell Lung Cancer in a Patient With Idiopathic Pulmonary Fibrosis: A Case Report and Literature Review. *Thorac Cancer* 11: 1720-1723.
12. Marwitz S, Turkowski K, Nitschkowski D, Weigert A, Brandenburg J, et al. (2020) The Multi-Modal Effect of the Anti-fibrotic Drug Pirfenidone on NSCLC. *Front Oncol* 9: 1550.
13. Selman M, Pardo A, King Jr TE (2012) Hypersensitivity Pneumonitis: Insights in Diagnosis and Pathobiology. *Am J Respir Crit Care Med* 186: 314-324.
14. Gill R, Matsusoka S, Hatabu H (2010) Cavities in the Lung in Oncology Patients: Imaging Overview and Differential Diagnoses. *Appl Radiol* 39: 10-21.



- Advances In Industrial Biotechnology | ISSN: 2639-5665
- Advances In Microbiology Research | ISSN: 2689-694X
- Archives Of Surgery And Surgical Education | ISSN: 2689-3126
- Archives Of Urology
- Archives Of Zoological Studies | ISSN: 2640-7779
- Current Trends Medical And Biological Engineering
- International Journal Of Case Reports And Therapeutic Studies | ISSN: 2689-310X
- Journal Of Addiction & Addictive Disorders | ISSN: 2578-7276
- Journal Of Agronomy & Agricultural Science | ISSN: 2689-8292
- Journal Of AIDS Clinical Research & STDs | ISSN: 2572-7370
- Journal Of Alcoholism Drug Abuse & Substance Dependence | ISSN: 2572-9594
- Journal Of Allergy Disorders & Therapy | ISSN: 2470-749X
- Journal Of Alternative Complementary & Integrative Medicine | ISSN: 2470-7562
- Journal Of Alzheimers & Neurodegenerative Diseases | ISSN: 2572-9608
- Journal Of Anesthesia & Clinical Care | ISSN: 2378-8879
- Journal Of Angiology & Vascular Surgery | ISSN: 2572-7397
- Journal Of Animal Research & Veterinary Science | ISSN: 2639-3751
- Journal Of Aquaculture & Fisheries | ISSN: 2576-5523
- Journal Of Atmospheric & Earth Sciences | ISSN: 2689-8780
- Journal Of Biotech Research & Biochemistry
- Journal Of Brain & Neuroscience Research
- Journal Of Cancer Biology & Treatment | ISSN: 2470-7546
- Journal Of Cardiology Study & Research | ISSN: 2640-768X
- Journal Of Cell Biology & Cell Metabolism | ISSN: 2381-1943
- Journal Of Clinical Dermatology & Therapy | ISSN: 2378-8771
- Journal Of Clinical Immunology & Immunotherapy | ISSN: 2378-8844
- Journal Of Clinical Studies & Medical Case Reports | ISSN: 2378-8801
- Journal Of Community Medicine & Public Health Care | ISSN: 2381-1978
- Journal Of Cytology & Tissue Biology | ISSN: 2378-9107
- Journal Of Dairy Research & Technology | ISSN: 2688-9315
- Journal Of Dentistry Oral Health & Cosmesis | ISSN: 2473-6783
- Journal Of Diabetes & Metabolic Disorders | ISSN: 2381-201X
- Journal Of Emergency Medicine Trauma & Surgical Care | ISSN: 2378-8798
- Journal Of Environmental Science Current Research | ISSN: 2643-5020
- Journal Of Food Science & Nutrition | ISSN: 2470-1076
- Journal Of Forensic Legal & Investigative Sciences | ISSN: 2473-733X
- Journal Of Gastroenterology & Hepatology Research | ISSN: 2574-2566
- Journal Of Genetics & Genomic Sciences | ISSN: 2574-2485
- Journal Of Gerontology & Geriatric Medicine | ISSN: 2381-8662
- Journal Of Hematology Blood Transfusion & Disorders | ISSN: 2572-2999
- Journal Of Hospice & Palliative Medical Care
- Journal Of Human Endocrinology | ISSN: 2572-9640
- Journal Of Infectious & Non Infectious Diseases | ISSN: 2381-8654
- Journal Of Internal Medicine & Primary Healthcare | ISSN: 2574-2493
- Journal Of Light & Laser Current Trends
- Journal Of Medicine Study & Research | ISSN: 2639-5657
- Journal Of Modern Chemical Sciences
- Journal Of Nanotechnology Nanomedicine & Nanobiotechnology | ISSN: 2381-2044
- Journal Of Neonatology & Clinical Pediatrics | ISSN: 2378-878X
- Journal Of Nephrology & Renal Therapy | ISSN: 2473-7313
- Journal Of Non Invasive Vascular Investigation | ISSN: 2572-7400
- Journal Of Nuclear Medicine Radiology & Radiation Therapy | ISSN: 2572-7419
- Journal Of Obesity & Weight Loss | ISSN: 2473-7372
- Journal Of Ophthalmology & Clinical Research | ISSN: 2378-8887
- Journal Of Orthopedic Research & Physiotherapy | ISSN: 2381-2052
- Journal Of Otolaryngology Head & Neck Surgery | ISSN: 2573-010X
- Journal Of Pathology Clinical & Medical Research
- Journal Of Pharmacology Pharmaceutics & Pharmacovigilance | ISSN: 2639-5649
- Journal Of Physical Medicine Rehabilitation & Disabilities | ISSN: 2381-8670
- Journal Of Plant Science Current Research | ISSN: 2639-3743
- Journal Of Practical & Professional Nursing | ISSN: 2639-5681
- Journal Of Protein Research & Bioinformatics
- Journal Of Psychiatry Depression & Anxiety | ISSN: 2573-0150
- Journal Of Pulmonary Medicine & Respiratory Research | ISSN: 2573-0177
- Journal Of Reproductive Medicine Gynaecology & Obstetrics | ISSN: 2574-2574
- Journal Of Stem Cells Research Development & Therapy | ISSN: 2381-2060
- Journal Of Surgery Current Trends & Innovations | ISSN: 2578-7284
- Journal Of Toxicology Current Research | ISSN: 2639-3735
- Journal Of Translational Science And Research
- Journal Of Vaccines Research & Vaccination | ISSN: 2573-0193
- Journal Of Virology & Antivirals
- Sports Medicine And Injury Care Journal | ISSN: 2689-8829
- Trends In Anatomy & Physiology | ISSN: 2640-7752

Submit Your Manuscript: <https://www.heraldopenaccess.us/submit-manuscript>